



## CARDIORISK AAA SCREENING

Patient Name: THOMPSON, JENNIFER Date: 03-26-2025

DOB: 02/01/1965 Sex: F

Referring Provider: AMY BASS

Vascular Technician: TIFANY DOUGLAS

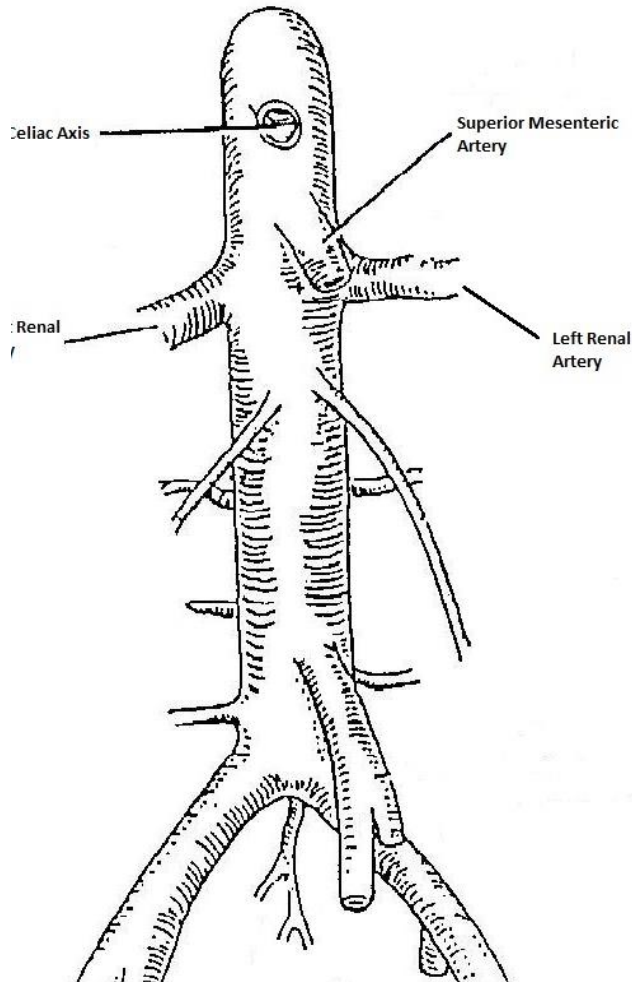

### Aorta Prox

1.3 cm Trans X 1.3 cm AP

### Aorta Mid

1.3 cm Trans X 1.3 cm AP

### Aorta Distal

1.3 cm Trans X 1.3 cm AP

Comments: No Abdominal Aortic Dilatation / Aneurysm was identified in the submitted images. No plaque was identified in the submitted images.



